

STEVE BIKO ACADEMIC HOSPITAL Tel: +27 12 354 2273 Fax: +27 12 354 1219



DEPARTMENT OF NUCLEAR MEDICINE FACULTY OF HEALTH SCIENCES

Patient Name:	VENTER, DAVID
Patient DOB:	01.07.1987 (Age:37)
Patient ID:	0005646611
Gender:	M
Exam date:	18.03.2025
Examination:	PET/CT scan whole body without contrast from 18.03.2025
Clinic/War	n.a.
d:	

Thank you for your referral. Performed Study: F-18 FDG PET/CT whole body without contrast done 18 March 2025

Indication:.

Restaging

Clinical History:

A 37 year old male known with hodgkin's lymphoma. Presenting with right axillary and right pectoral lymphadenopathy. Suspected reccurence.

Previous imaging:

18F- FDG PET/CT done 20 June 2018 demonstrated metabolic activity noted in the anterior mediastinum is unlikely to lymphomatous (Deauville X). Residual metabolic activity on the anterior mediastinum likely to be the thymus gland and a reduction in the nodal size when compared to the previous study

Procedure:

The patient was fasted overnight.

Fasting blood glucose = 5.0 mmol/L

Patient weight: 57 kg

6.2 mCi of 18F-FDG was injected intravenously followed by whole body non-contrast enhanced PET/CT imaging at 60 minutes post tracer injection.

PET findings:

Physiological FDG uptake was noted in the brain, ocular muscle, pharynx, myocardium, liver, spleen and gastrointestinal tract with excretion via the renal system.

Lymph nodes:

Increased uptake in following multiple lymph nodes as referenced with provided SUVmax:

- Congromerate right axilla, ref 8.0
- congromerate right pectoral, ref 10.56
- Right paratracheal level T3 3.83
- Right prevascular 7.75
- Left hilar 3.40
- Left costophrenic, ref -

Page 1 of 4



GAUTENG PROVINCE

REPUBLIC OF SOUTH AFRICA

STEVE BIKO ACADEMIC HOSPITAL Tel: +27 12 354 2273 Fax: +27 12 354 1219

- Periportal 5.15
- Para-aortic chain level L2-L4 4.27
- Aorto-caval chain level L2-L4 3.56
- Bilateral common iliac, ref: right 5.17
- Right internal iliac 4.6
- Right external iliac 5.84

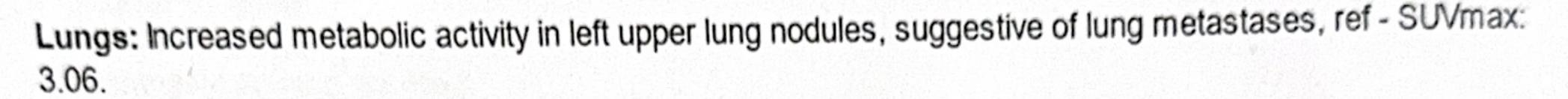



UNIVERSITEIT VAN PRETORIA UNIVERSITY OF PRETORIA YUNIBESITHI YA PRETORIA

DEPARTMENT OF NUCLEAR MEDICINE FACULTY OF HEALTH SCIENCES

Skeleton: Increased metabolic activity in the right ischial bone - SUVmax: 6.31

PET comment:

- Known hodgkin's lymphoma, previous chemotherapy with metabolic evidence of lymph nodal disease above and below the diaphragm with pulmonary and skeletal metastases.
- Compared to previous imaging findings are in keeping with disease reccurrence (Deuville 5).

CT findings:

Comparison made to previous CT from 20 June 2018 - images on agfa

Disease burden

New right axillary lymphadenopathy (largest in short axis)

- Level I 17.2mm
- Level IV prepectoral 21.2mm
- Multiple right pectoral nodes (laterally) 8.3mm.
 Cervical
- Level IV Rt 7.2mm.

Thoracic

- New prevascular 12.2mm (prev 6.3mm).
- Para-aortic (around aortic arch) 9mm (6.3mm) increased in size.
- Left para-tracheal 7.0mm.
- No hilar nodes.

Multiple new abdominal

- Left para-aortic/peripancreatic 12.8mm.
- Para-aortic 11.8mm.
- Aortocaval 9mm.
- Retrocaval 10.4mm.
- Periportal 15mm.
- Distal precaval 10.5mm.
- Distal para-aortic nodes 13.7mm.
- Right common iliac 6.3mm.
- Left common iliac 11.2mm.
- Right internal iliac 9.5mm.
- Paracaval 11.9mm

Page 2 of 4



STEVE BIKO ACADEMIC HOSPITAL Tel: +27 12 354 2273 Fax: +27 12 354 1219

Brain

- No cerebral or cerebellar lesions noted.
- Brain parenchyma has normal appearance.
- No abnormal enhancement.
- Ventricles are normal no hydrocephalus.
- Midline is central.
- Basal cisterns are patent. ٠
- Paranasal sinuses are clear. ٠
- Mastoid air cells are clear.
- Cranial bony elements are intact



PRETORIA

DEPARTMENT OF NUCLEAR MEDICINE FACULTY OF HEALTH SCIENCES

Neck and Chest

- Multiple new pulmonary nodules in the lingula segment of the left upper lobe some with 'tree-in-bud' pattern - most likely infective.
- The rest of the lung fields are clear. •
- No pleural effusions noted •
- Heart and great vessels are within normal limits. •
- Tracheobronchial tree is normal.
- Thyroid gland and oesophagus are normal. ٠

Abdomen and Pelvis

- No free intra-abdominal fluid or air.
- Liver has normal homogenous appearance with no dilated intrahepatic ducts.
- Gallbladder, pancreas and spleen are normal.
- Kidneys and adrenal glands are normal bilaterall.
- Stomach, small bowel and colon have normal appearance
- Urinary bladder is normal.
- Prostate gland is not enlarged.
- Bilateral testes are homogenous.

Skeletal

No lucent or sclerotic lesions in spine, pelvis or thoracic cage

CT impression:

- Known with Hodgkin's lymphoma with disease progression:
- Multiple new right axillary/pectoral nodes, thoracic and abdominopelvic nodes as described.
- No splenic or hepatic lesions.
- No skeletal lesions noted on CT.
- Multiple new pulmonary nodules in the lingula segment of the left upper lobe some with 'tree-in-bud' pattern - most likely infective. However, pulmonary metastases cannot be entirely ruled out. Interval follow up CT chest is advised to evaluate nodules.

Conclusion/Impression:

Known hodgkin's lymphoma, previous chemotherapy with metabolic and morphologic evidence of lymph nodal disease above and below the diaphragm.

Page 3 of 4





UNIVERSIT	E I T T Y	VAN OF P	P	R E T	10	RIA
TUNIBESI	THE	YAP	1	E	01	RIA

STEVE BIKO ACADEMIC HOSPITAL Tel: +27 12 354 2273 Fax: +27 12 354 1219

DEPARTMENT OF NUCLEAR MEDICINE FACULTY OF HEALTH SCIENCES

- In view of the overall picture, the findings in the lungs and skeleton are thought to be metastatic. ٠
- Compared to previous imaging findings are in keeping with disease reccurrence (Deuville 5). ٠

ADDENDUM: Version 1 from 01.04.2025 09:07 of Kabunda, Joseph

Created by NUK Registrar Created date/time Created by RAD Registrar Created date/time Approved by RAD Consultant Approved date/time Approved by NUK Consultant Approved date/time

Dr Hilda Nambambi Nuclear Med Physician 18.03.2025 17:38 Dr Nthabiseng Motubatse Registrar Radiologist 18.03.2025 17:38 Dr Hilda Nambambi Nuclear Med Physician 18.03.2025 17:38 Joseph Kabunda Nuclear medicine Consultant 18.03.2025 17:38

